



# cerabone®

# **NATURAL BOVINE BONE**GRAFTING MATERIAL

Scientific and clinical evidence



# botiss regeneration system

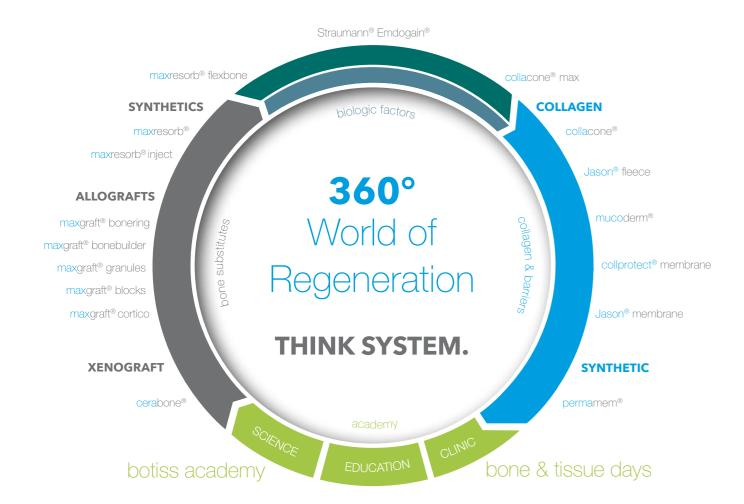

#### Development / Production / Distribution



cerabone®

Natural bovine



maxgraft® cortico



Processed allogenic





maxgraft® bonebuilder

allogenic bone implant



maxgraft® bonering

Processed allogenic



inject

Synthetic injectable





flexbone





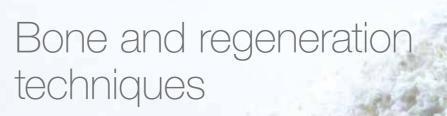



Bone graft materials are applied to replace and regenerate bone matrix lost by various reasons such as tooth extraction, cystectomy or bone atrophy following loss of teeth or inflammatory processes. For the filling of bone defects, the patient's own (autologous) bone is considered the "gold standard", because of its biological activity due to vital cells and growth factors. Nevertheless, the harvesting of autologous bone requires a second surgical site associated with an additional bony defect and potential donor site morbidity.

In addition, the quantity of autologous bone is limited. Today, due to a constant development, bone graft materials provide a reliable and safe alternative to autologous bone grafts.

Clinicians can choose between a variety of different bone graft materials and augmentation techniques.

Bone graft materials are classified by their origin into four groups (see classification on right side).

#### The GBR/GTR technique

The principle of Guided Bone Regeneration (GBR) or Guided Tissue Regeneration (GTR) is based on the separation of the grafted site from the surrounding soft tissue by application of a barrier membrane. Membranes act as a barrier to avoid the ingrowth of the faster proliferating fibroblasts and/ or epithelium into the defect, and to maintain the space for controlled regeneration of bone.

Guided Tissue Regeneration (GTR)

The application of a bone graft material into the defect prevents a collapse of the membrane, acting as a place holder for the regenerating bone and as an osteoconductive scaffold for the ingrowth of blood vessels and bone forming cells.

cerabone® 1.0 - 2.0 mm

cerabone® 0.5 - 1.0 mm

#### Classification

#### **Autologous**:

- Patient's own bone, mostly harvested intraorally or from the iliac crest
- Intrinsic biological activity

#### **Allogenic:**

- Bone from human donors (multi-organ donors or femoral heads of living donors)
- Natural bone composition and structure

#### Xenogenic:

- From other organisms, mainly bovine origin
- Long-term volume stability

#### **Alloplastic:**

- Synthetically produced, preferably calcium phosphate ceramics
- No risk of disease transmission



Emdogain®





max



collacone®



Jason® fleece



mucoderm<sup>®</sup>

3D-stable soft tissue (Collagen)



collprotect<sup>®</sup> membrane

Native collager



Jason® membrane

Native pericardium GBR / GTR



High-density PTFE



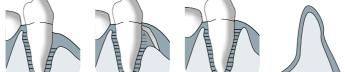



Guided Bone Regeneration (GBR)



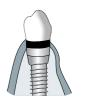

For large defects a mixture of autologous or allogenic bone, which has excellent biological potential, and a bone graft material for volume stability of the grafting

#### Xenogenic bone graft materials

Xenogenic bone grafts are derived from animals, preferably of bovine origin. Bovine bone materials can be deproteinized by heating (sintering) to minimize the risk of allergic reactions and disease transmission1.

Bovine bone materials have a long tradition, are very well documented, and their clinical application has found wide-ranging acceptance. The removal of all proteins transforms them into biologically derived hydroxyapatite ceramics. It's important to chose a manufacturing process that preserves the natural three-dimensional bone structure with interconnecting pores, so that the material strongly resembles the human bone. In addition, a highly structured surface supports the formation of new bone matrix and thus the osseous integration that is the basis for an excellent volume stability of the augmented site.

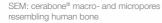

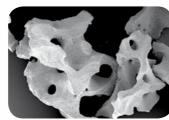

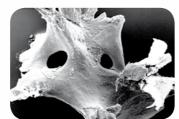

SFM picture of human bone

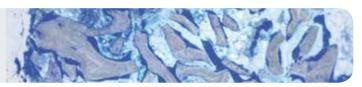

Histology of cerabone® six nonths after sinus lift; optimal

#### cerabone® -NATURAL BOVINE BONE GRAFTING MATERIAL

cerabone® is derived from bovine bone in an established high-temperature heating process (sintering) guaranteeing high safety.

Beside safety and reliablity of the product and the production process, the material fulfills all other important requirements for the clinical success of a bovine bone graft material:

- Phase pure hydroxyapatite without organic components
- Rough and open porous structure comparable to native human bone
- Excellent hydrophilicity enabling a rapid uptake of blood
- Optimal biocompatibility proven in various in vitro and in vivo tests
- Rapid and controlled osseous integration

These characteristics are the basis for the excellent clinical results of cerabone® demonstrated by high volume stability of the grafted site, complete integration into newly formed bone matrix and the resulting high bone density<sup>2</sup>.



cerabone® has excellent biofunctionality; superior hydrophilicity and blood uptake

#### Murugan et al. (2003). Heat-deproteinated xenogeneic bone from slaughterhouse waste: Physico-chemical properties. Bull Mater Sci 26:523-528.

## Indications for cerabone®

#### Periodontology

Intraosseous defects (1 - 3 walls) Furcation defects (class I - II)

#### **Implantology and Oral and CMF Surgery**

- Sinus floor elevation
- Horizontal augmentation
- Vertical augmentation
- Ridge preservation
- Peri-implant defects
- Socket preservation
- Bone defect augmentation

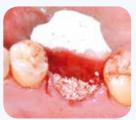

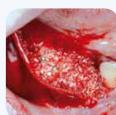

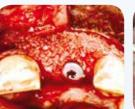

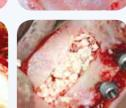



#### **Product Specifications**

#### cerabone® granules

rtNo.	Particle Size	Content
510 511 512 515 520 521 522	0.5 - 1.0 mm 0.5 - 1.0 mm 0.5 - 1.0 mm 0.5 - 1.0 mm 1.0 - 2.0 mm 1.0 - 2.0 mm 1.0 - 2.0 mm	1 x 0.5 ml 1 x 1.0 ml 1 x 2.0 ml 1 x 5.0 ml 1 x 0.5 ml 1 x 1.0 ml 1 x 2.0 ml
525	1.0 - 2.0 mm	1 x 5.0 ml

#### cerabone® block

ArtNo.	Dimension	Content
720	20 v 20 v 10 mm	1 v hlock



<sup>&</sup>lt;sup>2</sup> Rothamel et al. (2011). Sinus floor Elevation using a sintered, natural bone mineral. zzi 27(1).

# cerabone®: Safety and reliability made in Germany

cerabone® is made of cancellous bone from the femoral heads of domestic cattle.

The processes of procurement and processing/production of this bovine material meets strict safety requirements. Thus the risk of BSE transmission can be considered negligible.

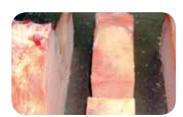

Sintering

Heating up



#### **UNIQUE MANUFACTURING PROCESS**

Both, product and process of procurement of the raw material as well as the production process are fulfilling the German and EU-regulatory and security requirements for bovine bone grafts including EN ISO 22442-1, -2 and -3, as well as Commission Regulation (EU) No 722/2012.



The proprietary manufacturing process of cerabone<sup>®</sup> is based on high-temperature treatment (sintering):

- Cell-friendly, biomimetically structured, rough surface
- Complete removal of organic components and albuminous impurities
- Negligible risk of allergic reactions or rejection

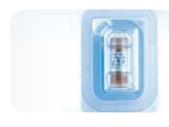

#### **CE MARKING**

- CE certification of cerabone® was issued in 2002
- The product is available in the orthopedic field since 2002 and is on the dental market since 2006



#### **STERILE AND STORABLE**

cerabone® is available as granules and in block form, which are sealed in primary and secondary blister packaging and sterilized with gamma irradiation. cerabone® can be stored at room temperature for up to three years.

# cerabone®: 100% pure mineral bone phase

cerabone® consists of the pure mineral phase of bovine bone.

No other phases besides hydroxyapatite are detectable. The

high phase purity leads to maximal volume stability. In addition,

the absence of organic components ensures the high safety of cerabone®

#### Results from Prof. Dr. C. Vogt, University of Hannover

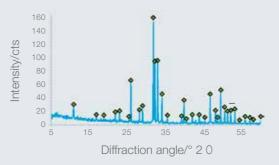

X-ray diffractometry: mineral phases and crystallinity.

Narrow peaks and low baseline<sup>3</sup>. cerabone<sup>®</sup> shows high crystallinity and 100% purity.

Infrared spectroscopy: molecular fingerprint. Characteristic peaks of phosphate and hydroxy groups of hydroxyapatite<sup>3</sup>.

No other organic phases detectable.

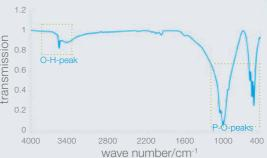



Thermogravimetric analysis showing combustion of organic components.

No mass loss by heating cerabone® up to 1000°C<sup>4</sup>. Complete removal of organic components (cells, collagen) by sintering process.

<sup>&</sup>lt;sup>3</sup> Prof. C. Vogt, Leibniz University Hanover, Protocol on the analysis of bone graft material, 2012.

<sup>&</sup>lt;sup>4</sup> Tadic et al. (2004). A thorough physicochemical characterisation of 14 calcium phosphate-based bone substitution materials in comparison to natural bone. *Biomaterials* 25:987–994.

# Topography and hydrophilicity as key success factors Optimal adhesion and ingrowth of cells,

Scanning electron microscope (SEM) pictures show the highly structured surface of cerabone® as well as the macro- and micropores.



les migration of cells, penetration of blood vessels and integration of the particles

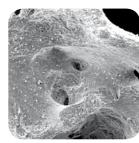

proteins and blood vessels

The capillary effect of the micropores leads to a quick blood uptake



excellent and homogenous surface

### Pore distribution of cerabone®5 800 700 600 400

300- 600- 900- 1200- 1500- 1800- >2100 600 900 1200 1500 1800 2100 Pore size (µm)

#### **Excellent hydrophilicity of cerabone**\*

cerabone®'s rapid and complete hydration with Its strong capillary action facilitates fast and blood or saline solution is crucial for excellent for the final clinical success.

efficient penetration of the material particles with handling characteristics, new bone formation and fluids, nutrients and blood through the threedimensional, porous trabecular bone network, resulting in excellent handling and reliability in the daily clinical use.

Good hydrophilicity and fast blood uptake of cerabone® 3













#### <sup>5</sup> Seidel and Dingeldein (2004). Cerabone® - Bovine Based Spongiosa Ceramic. Mat.-wiss. u. Werkstofftech. 35:208–212.

# cerabone® serves as an excellent matrix for bone regeneration

#### cerabone\* and growth factors

In vitro experiments from Prof. Dr. H. Jennissen and Dr. M. Laub University of Duisburg-Essen/Morphoplant GmbH

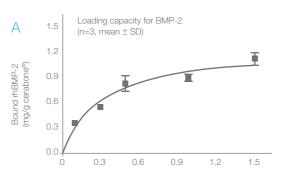

In vitro experiments show that cerabone® can be loaded with up to 1 mg BMP-2/g.

#### Bone biology:

Scientific results from in vitro experiments

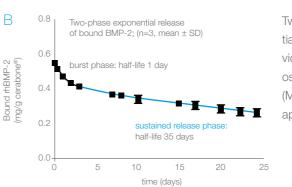

Two-phase controlled exponential release of BMP-2 may provide cerabone® with enhanced osseointegration (Morphoplant GmbH; patent application WO 2009/056567).

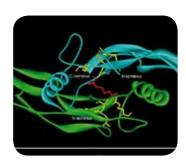

#### Growth of osteoblasts and osteoclasts on cerabone®

In vitro results from Prof. Dr. D. Rothamel, Clinic Mönchengladbach, University of Düsseldorf and PD Dr. C. Reichert, University of Bonn

The rough surface also promotes the adhesion of serum proteins and cells onto the surface. Osteoblast-like cells quickly adhere to the cerabone® particles. Only attached osteoblasts can start to produce new bone matrix leading to the osseous integration of the cerabone® particles. Another study indicated that the good adherence of osteoclasts promotes the superficial remodeling of the particles.

#### Proliferation of osteoblasts on cerabone®

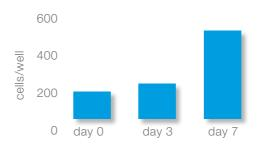

<sup>&</sup>lt;sup>6</sup> Konermann et al. (2014). Bone substitute material composition and morphology differentially modulate calcium and phosphate release through osteoclast-like cells. International journal of oral and maxillofacial surgery 43:514-521.

Colonialization of cerabone® by osteoblasts Prof. Dr. Dr. D. Rothamel, Clinic Mönchen-

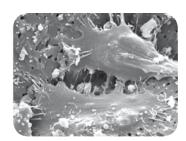

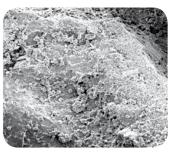

PD Dr. C. Reichert, University of Bonn<sup>6</sup>

## Stem cell research

#### Interaction of cerabone\* with stem cells

#### In vitro results from Prof. Dr. B. Zavan, University of Padova

cerabone® supports the differentiation of attached stem cells into osteoblasts that produce new bone matrix.

Collagen, osteopontin, osteonectin and osteocalcin are proteins of the extracellular bone matrix that can be used as markers for bone formation. Their detection 14 days after seeding stem cells on cerabone® indicates the correct differentiation of the cells.

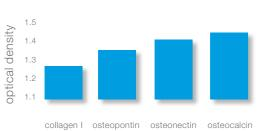

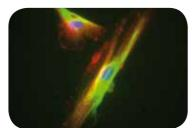

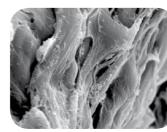

Immunofluorescence staining of stem cells

Stem cells seeded on cerabon

#### Tissue integration and cellular degradation

# *In vivo* data from a mouse model by Prof. Dr. Dr. S. Ghanaati, University of Frankfurt a. M.

15 days after implantation into the subcutaneous tissue (CT) of mice, cerabone® (CB) is embedded within a well vascularized granulation tissue (blood vessels marked by arrows). No fibrous encapsulation or inflammatory reactions are observed. Mononuclear and multinuclear cells (arrow heads) indicate the onset of cellular degradation of the cerabone® particles.

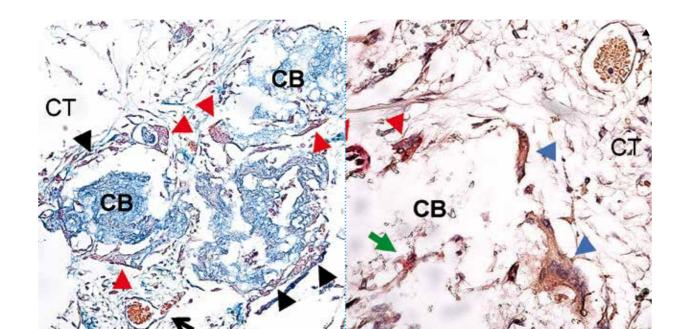

# Maximal stability and good osseous integration of cerabone®

#### Histological studies on cerabone®

Compressive force (N) 1670±120 Compressive resistance (N/cm²) 420±32 Shear force (N/cm²) 124±35

124±35 dime

4510±770 564±96 338±200

dimension (mm)

#### In vivo

Results from Prof. Dr. Z. Artzi, University of Tel Aviv<sup>7</sup>

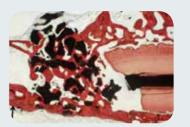

#### Animal study

cerabone® - osteoconduction and bony regeneration

Optimal bone regeneration after bone defect treatment with cerabone® was demonstrated in an animal study.

Bony defects following apicoectomy, were filled with cerabone®.

The histological examination showed a complete bridging of the osteotomy orifice after three months and a well established new bone (NB) and cementum formation (CEM) around the cerabone® particles.

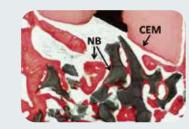

Section of maxillary block stained with Stevenels blue and Van Gieson's picro

#### Clinical study

**cerabone\* - osseous integration and optimal stability**Sinus lift study from Prof. Dr. D. Rothamel,
Clinic Mönchengladbach, University of Düsseldorf8

A study on 12 patients showed that cerabone® acts as an osteoconductive material that supports the regeneration of bone after sinus floor elevation surgery. After six months the particles of all biopsies were completely integrated into the newly formed bone matrix, while the grafted area showed excellent volume stability.

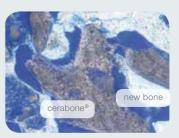

Biopsy taken six months after sinus floor elevation. cerabone® particles are covered by a layer of newly formed bone matrix

<sup>7</sup> Artzi et al. (2012). Effect of Guided Tissue Regeneration on Newly Formed Bone and Cementum in Periapical Tissue Healing after Endodontic Surgery: An In Vivo Study in the Cat. Journal of Endodontics 38:163–169.

8 Rothamel et al. (2011). Sinus floor elevation using a sintered, natural bone mineral - A histological case report study. zzi 27(1): 60.

#### **CLINICAL CASE BY**

Dr. Marius Steigmann, Neckargemünd, Germany

# CERABONE® FOR COVERAGE OF IMPLANT DEHISCENCE AND RIDGE AUGMENTATION

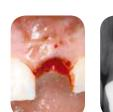

Extraction of tooth 21 after endodontic treatment

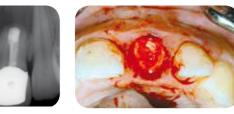

Application of collacone® for stabilization of the blood clot

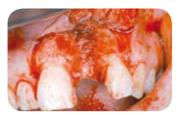

Buccal bone defect after eight weeks healing time

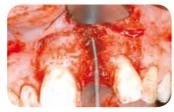

A periodontal probe demonstrates the vertical extension of the defect



**CLINICAL CASE BY** 

Dr. Viktor Kalenchuk, Chernivtsi, Ukraine

Clinical situation with narrow alveolar ridge in the lower jaw

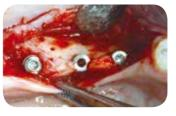

RIDGE AUGMENTATION WITH CERABONE® AND COLLPROTECT® MEMBRANE

3.5 mm dental implants inserted with inefficient immersion of dental implant platforms

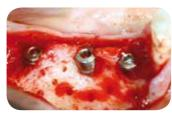

Implants inserted and cortical bone perforated, vestibular view

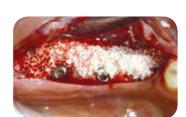

Alveolar ridge form and size renewal around implants with cerabone®

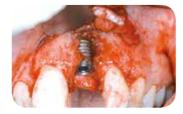

Implant placed into the former extraction socket

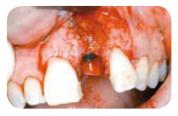

Surface of the implant is covered with autologous bone

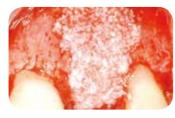

Coverage of the autologous bone with cerabone® (0.5 - 1.0 mm)

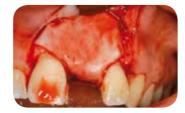

Covering of the bone substitute with Jason® membrane

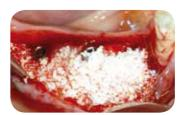

cerabone® particles size 0.5 - 1.0 mm in place

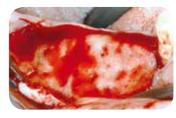

Covering augmentation site with collprotect® membrane

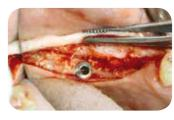

Situation at re-entry six months post-operative, implants partly covered by new bone matrix

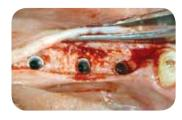

Implants uncovered, good integration of cerabone® particles

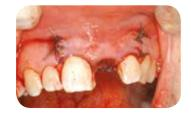

Closure of the site using single sutures after periosteum slitting

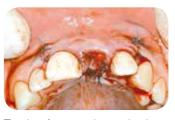

Tension-free suturing maintains undisturbed healing

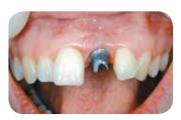

Abutment installation after implant uncovering, six months after implantation

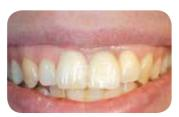

Final prosthetic restoration with a full-ceramic crown

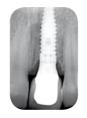

Radiographic control five years post-operative



#### Rehydration

Due to its excellent hydrophilicity, cerabone® particles adhere to each other after mixing with blood or sterile saline solution, allowing optimal handling and good adaptation to surface contours.



#### Particle Size

Small cerabone® particles (0.5 - 1.0 mm) allow good adaptation to surface contours; they are especially useful for lateral augmentations or to fill voids when working with autologous bone blocks.

For sinus lift and extensive augmentations the use of large cerabone® particles (1.0 - 2.0 mm) is recommended. The increased space between the large particles enables a better vascularization and improves the regeneration of larger defects.



#### Contour maintenance

For augmentations in the aesthetic region cerabone® provides long-term dimensional stability and therefore a good bone bed to support an optimal contour of the soft tissue and sustained aesthetic result.

12

#### **CLINICAL CASE BY**

Dr. Marius Steigmann, Neckargemünd, Germany

#### **CERABONE® FOR HORIZONTAL AUGMENTATION**

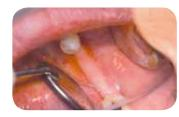

Atrophic alveolar ridge in the left mandible

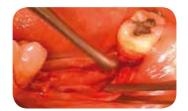

After mucoperiosteal flap elevation, the extensive bone resorption is visible

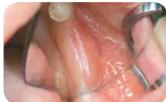

Clinical view six months after augmentation reveals healthy soft tissue situation

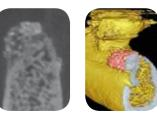

Preoperative cone beam scan revealing good osseous formation of the augmented site

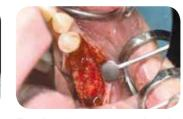

months after augmentation with cerabone® particles and Jason® membrane

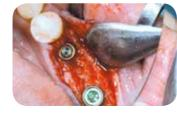

insertion of the two implants

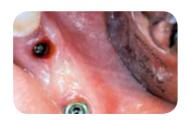

soft tissue

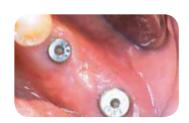

Insertion of gingiva formers allow for soft tissue maturation

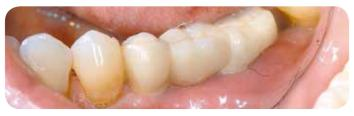

Final prosthetic restoration with ceramic bridge



#### Antibiotic prophylaxis

Especially before large volume augmentations the patient can be prophylactically adminstered antibiotics, e.g. by starting the antibiosis one day prior to surgery or at least one hour before the surgery by ingestion of a full daily dose.

#### **CLINICAL CASE BY**

Dr. Paolo Di Capua, Tel Aviv, Israel

#### **SOCKET PRESERVATION WITH CERABONE®, JASON® MEMBRANE AND PERMAMEM®**

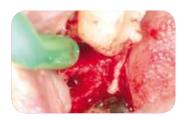

Situation after tooth extraction Socket grafted with cerabone®

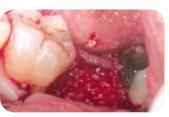

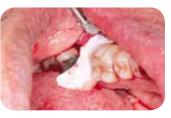

Placement of Jason® membrane Augmented socket completely over the augmented socket

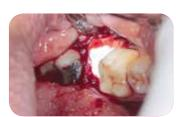

covered with Jason® membrane

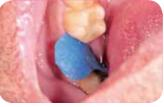

Placement of permamem®

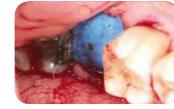

Augmented socket completely covered with permamem®

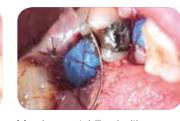

Membrane stabilized with cross suture. Open healing of the membrane

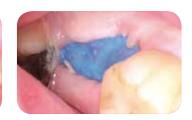

Situation four weeks postoperative

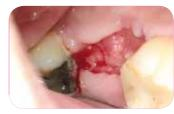

Situation four weeks postoperative after removal of permamem®

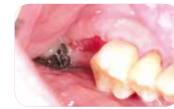

Situation five weeks postoperative

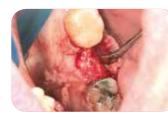

Re-entry

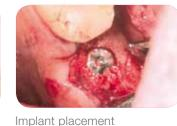

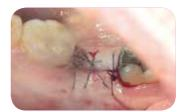

Primary wound closure

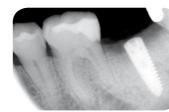

Radiographic control

#### **CLINICAL CASE BY**

Prof. Dr. Daniel Rothamel, Clinic Mönchengladbach, University of Düsseldorf, Germany

#### TWO-STAGE SINUS LIFT WITH CERABONE® AND JASON® MEMBRANE

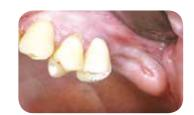

Clinical situation before surgery

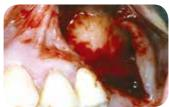

Surgical presentation of the atrophic alveolar ridge

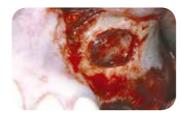

Preparation of lateral sinus window

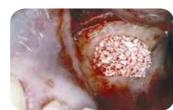

Filling of the sinus cavity with cerabone®

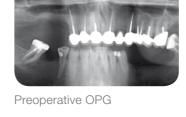

**CLINICAL CASE BY** 

Dr. Damir Jelušić, Opatija, Croatia

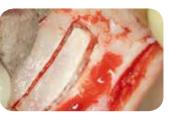

SINUS FLOOR ELEVATION WITH CERABONE® AND JASON® MEMBRANE

Preparation of a lateral window for sinus floor elevation

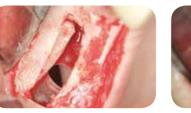

Perforation of the Schneiderian membrane visible after preparation of the lateral window

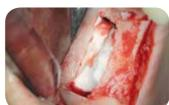

Jason® fleece inserted into the sinus cavity to cover the Schneiderian membrane

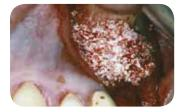

Additional lateral augmentation with cerabone®

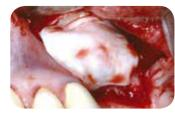

Covering of the augmentation site with the slowly resorbing Jason® membrane

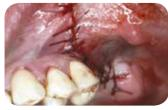

Tension-free wound closure

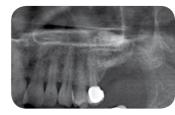

Detail of OPG showing radiopacity of cerabone®

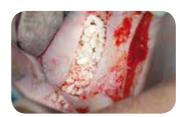

Filling of the sinus cavity with cerabone® (particle size 1.0 - 2.0 mm)

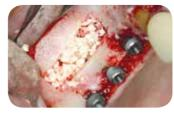

Simultaneous placement of three implants

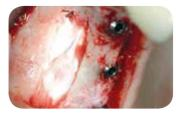

Jason® fleece covering the lateral sinus window

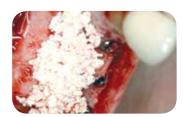

Additional horizontal augmentation with cerabone® (particle size 1.0 - 2.0 mm)

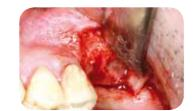

Very good integration of cerabone® particles without soft tissue encapsulation

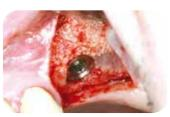

Implant placed in sufficient bone matrix

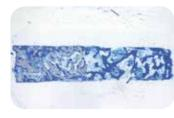

Trephine biopsy taken at implant insertion



Detail of the histology showing cerabone® particles covered by newly formed bone matrix

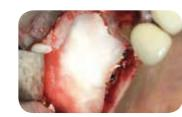

Covering of the augmentation site with Jason® membrane

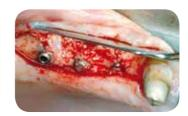

Re-opening six months after implantation, stable integration of the cerabone® particles

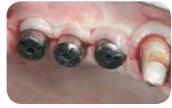

Placement of gingiva formers

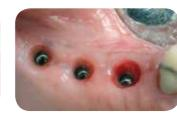

Good situation after removal of ginigva formers, six weeks after re-opening



#### Schneiderian membrane perforation

In case of a small perforation (< 5 mm) of the Schneiderian membrane during sinus floor elevation, the application of a collagen membrane (e.g. Jason® membrane or collprotect® membrane) is a useful tool for perforation coverage. Instruct the patient to avoid sneezing for two weeks and prescribe antibiotics and swelling prophylaxis (e.g. xylomethazoline). Never continue if you find an acute sinusitis with presence of pus.



#### Membrane coverage

For better and more predictable results we always recommend to cover the augmentation area (and the lateral sinus window after sinus floor elevation) with a collagen membrane (e.g. collprotect® membrane or Jason® membrane).

16

#### **CLINICAL CASE BY**

Dr. Damir Jelušić, Opatija, Croatia

#### **SOCKET PRESERVATION WITH CERABONE®**

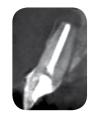

and 21 after endodontic treatment

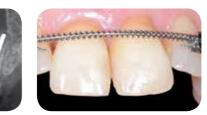

Teeth 11 and 21 not worth saving and planned for extraction

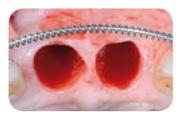

Situation after extraction of the front teeth

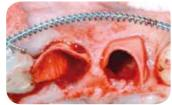

Jason® membranes placed within the extraction sockets

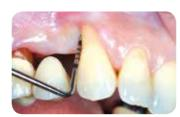

**CLINICAL CASE BY** 

**COLLPROTECT® MEMBRANE** 

Preoperative defect measure-

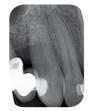

Preoperative x-ray showing intrabony defect

PD Dr. Raluca Cosgarea and Prof. Dr. Dr. Anton Sculean,

University of Marburg, Germany and University of Bern, Switzerland

**REGENERATION OF INTRABONY DEFECTS WITH CERABONE® AND** 

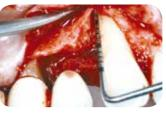

Defect presentation after preparation of mucoperiosteal flap



Rehydration of cerabone® particles

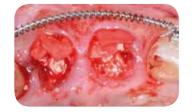

Filling of the sockets with cerabone®

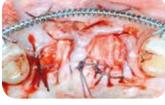

Jason® membrane turned down over the socket and sutured

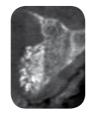

Post-operative CT four months after extraction, good preservation of the ridge

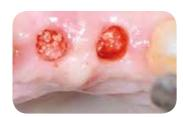

Flapless implant placement (punch technique) four months after socket preparation; good integration of cerabone® particles



collprotect® membrane cut to shape

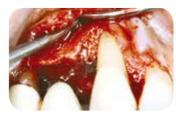

Filling of intrabony defect with cerabone®

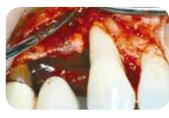

collprotect® membrane in place Wound closure

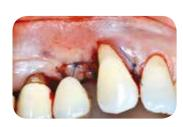

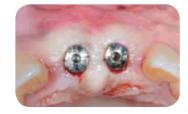

Placement of gingiva formers

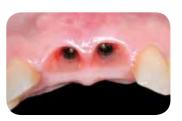

Final prosthetic situation with individual emergence profile created with provisional crowns (Four months post implantation)

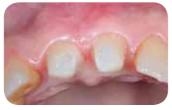

Individualized zirconium abutments

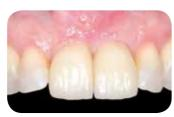

Final prostethic restoration with ceramic crowns

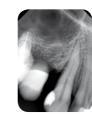

X-ray control X-ray at 24 at 12 months months postpost-operative operative

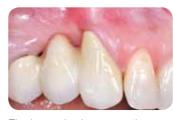

Final prosthetic restoration



#### Application of the granules

Avoid to compress the cerabone® particles excessively at the defect site. Open space between the particles permits blood vessel ingrowth and the formation of new bone matrix.



#### Sterile application

Pay attention to sterile application of the substitute, e.g. by using new instruments for granule insertion (and trimming of membranes). Prior contact to saliva may contaminate your graft.





# Innovation. Regeneration. Aesthetics.

soft tissue

education

hard tissue

botiss biomaterials GmbH Hauptstr. 28 15806 Zossen Germany

Tel.: +49 33769 / 88 41 985 Fax: +49 33769 / 88 41 986

www.botiss.com www.botiss-dental.com facebook: botissdental